





www.elsevier.es/rgmx

## SCIENTIFIC LETTER

# Resolution of complex choledocholithiasis with removable metal stent. A case report\*



# Resolución de coledocolitiasis compleja con stent metálico removible. Reporte de un caso

Extraction can turn out to be complex in 15-20% of chole-dochal stones due to size (> 15 mm), number ( $\geq$  3), or the container-content dissociations determining impactions. <sup>1,2</sup> Under these adverse circumstances, other endoscopic techniques should be applied: large-volume balloon dilation or mechanical, laser, or electrohydraulic lithotripsy. <sup>3-5</sup> If therapeutic success is not achieved, the placement of plastic biliary stents is employed as a bridge until definitive intervention. Over the last decade, the useof self-expanding metal stents in the context of benign biliary pathology has increased, but their role in treating biliary stones has not been described. <sup>6-8</sup>We present herein the case of complex bile duct stones resolved through the placement of a removable metallic biliary stent.

A 59-year-old woman had a past medical history of chole-cystectomy and severe aortic stenosis. She sought medical attention for intense epigastric pain irradiating to the upper right quadrant and back,accompanied with jaundice and choluria of 15-day progression. A liver function test showed cholestasis and abdominal ultrasound revealed dilated intrahepatic and extrahepatic bile ducts with a 20 mm stone in the retropancreatic part of thebile duct.

She underwent endoscopic retrograde cholangiopancreatography that revealed dilated bile ducts with multiple giant stones, one of which was square-shaped (> 20 mm)and impacted in the middle bile duct (fig. 1).

Ample sphincteropapillotomy was performed with sequential dilation using a large balloon until reaching a diameter of 15 mm.

A mechanical lithotripsy basket was introduced that did not open completely and the stone was unable to be retrieved.

The decision was made to place a totally covered 10 mm x 80 mm metal stent (WallFlex® Biliary, Boston Scientific, MA, USA) (fig. 1).

A repeat endoscopic cholangiography was performed 6 weeks later identifying hyperplastic tissue atthe distal end of the stent, at the papilla of Vater (fig. 2). Through insufflation of a 12 mm dilating balloon inside the stent, it was dislodged from the hyperplastic tissue and removed with a polypectomy loop.

The cholangiogram showed multiple stone fragments under 10 mm that were completely removed with a biliary extraction balloon and Dormia basket (fig. 2).

The patient has had no biliary intercurrence during follow-up.

Many authors have stressed the importance of plastic biliary stents in the management of complex stones because they ensure bile duct permeability and exert friction on the stones, resulting in their fragmentation. However, the reported bile duct stone clearance rates after plastic stent removal are between 40 and 70%.<sup>6-9</sup>

The particularities of covered metal stents have increased resolution rates to 91%. Their radial expansion force compresses and applies friction to the stones, fragmenting them, softening them, and reducing their size. In addition, they exert sustained dilation on the papilla, as well as the distal bile duct, improving the container-content relation. Published studies have reported higher bile duct stone clearance rates with fewer procedures, making this technique more cost-effective than the placement of plastic stents. <sup>2,7-9</sup>

No major complications have been reported in relation to either the placement or removal of these stents. A low percentage of distal migration and papillary tissue hyperplasia with no clinical repercussions has been reported. <sup>8,9</sup>

We should underline that this technique does not represent a risk for patients that have a gallbladder, given that there has been no evidence of increased rates of cholecystitis associated with the use of covered metal stents. <sup>10</sup>

Our patient presented with severe aortic stenosis that contraindicated surgical management and so resolution had to be attained with the least number of interventions possible. This demanded a method that would work on both

<sup>&</sup>lt;sup>☆</sup> Please cite this article as: Curvale C, Guidi M, Hwang H, De Maria J, Matanó R. Resolución de coledocolitiasis compleja con *stent* metálico removible. Reporte de un caso. Revista de Gastroenterología de México. 2016;81:56–58.

2 SCIENTIFIC LETTER

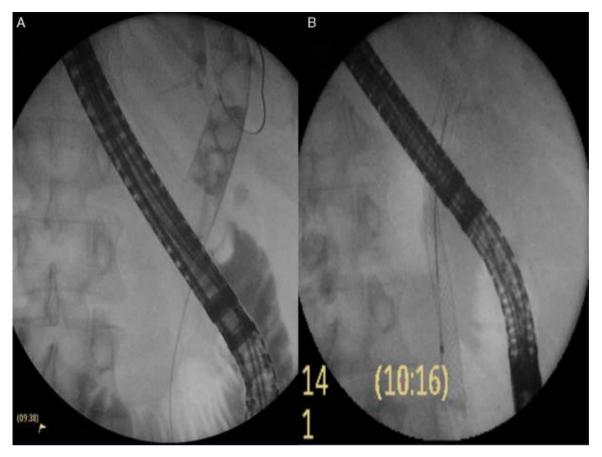

**Figure 1** A) Initial cholangiogram: a 20 mm square-shaped stone impacted in the middle bile duct, and multiple stones on top of it. B) Placement of the completely covered self-expandable metal biliary stent.

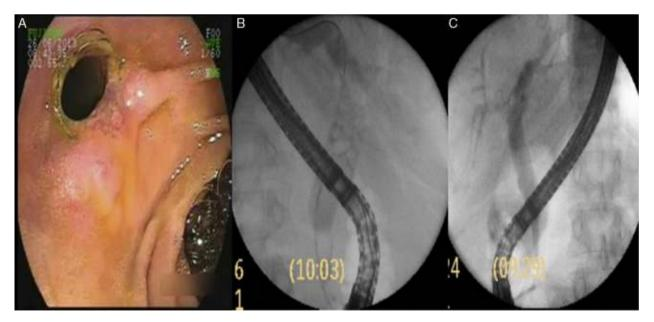

Figure 2 A) Hyperplasia at the distal end of the stent. B) Cholangiogram: multiple bile duct stones smaller than 10 mm. C) Final cholangiogram: cleared biliary tree.

SCIENTIFIC LETTER 3

the content (stone) and the container (distal bile duct). The covered metal stent met all the necessary conditions to be the most effective option.

In conclusion, for patients with failed initial stone extraction, the placement of a covered, self-expanding metallic biliary stent can be safe and effective for attaining transitory biliary drainage. In addition, through the exertion of radial force, stone fragmentation and papillary dilation are achieved. Randomized and controlled trials are required to validate this technique for the management of complex stones.

#### Financial disclosure

No financial support was received in relation to this article.

### Conflict of interest

The authors declare that there is no conflict of interest.

## **Acknowledgements**

The authors wish to thank the Research Area of the *Hospital El Cruce Dr. Néstor Carlos Kirchner*, and especially the physicians Maximiliano De Abreu and Laura Antonietti for their collaboration in preparing this manuscript.

#### References

- Itoi T, Itokawa F, Sofuni A, et al. Endoscopic sphincterotomy combined with large balloon dilation can reduce the procedure time and fluoroscopy time for removal of large bile duct stones. Am J Gastroenterol. 2009;104:560-5.
- 2. Horiuchi A, Nakayama Y, Kajiyama M, et al. Biliary stenting in the management of large or multiple common bile duct stones. Gastrointest Endosc. 2010;71:1200–3.

- Binmoeller KF, Schafer TW. Endoscopic management of bile duct stones. J Clin Gastroenterol. 2001;32:106–18.
- Ersoz G, Tekesin O, Ozutemiz AO, et al. Biliary sphincterotomy plus dilation with a large balloon for bile duct stones that are difficult to extract. Gastrointest Endosc. 2003;57: 156-9
- Binmoeller KF, Brückner M, Thonke F, et al. Treatment of difficult bile duct stones using mechanical, electrohydraulic and extracorporeal shock wave lithotripsy. Endoscopy. 1993;25:201–6.
- Jeng KS, Sheen IS, Yang FS. Are expandable metallic stents better than conventional methods for treating difficult intrahepatic biliary strictures with recurrent hepatolithiasis? Arch Surg. 1999;134:267-73.
- 7. Mizukami Y, Saito H, Obara T, et al. Temporary use of an accuflex stent for unextractable common bile duct stones. J Gastroenterol Hepatol. 2000;15:680–3.
- 8. Minami A, Fujita R. A new technique for removal of bile duct stones with an expandable metallic stent. Gastrointest Endosc. 2003;57:945–8.
- Cerefice M, Sauer B, Kahaleh M, et al. Complex biliary stones: treatment with removable self-expandable metal stents: a new approach. Gastrointest Endosc. 2011;74:520-526.
- Saleem A, Leggett CL, Baron TH, et al. Meta-analysis of randomized trials comparing the patency of covered and uncovered self-expandable metal stents for palliation of distal malignant bile duct obstruction. Gastrointest Endosc. 2011;74, 321-327.e1-3.

C. Curvale, M. Guidi\*, H. Hwang, J. De Maria, R. Matanó

Gastroenterology Service, Hospital de Alta Complejidad en Red El Cruce ''Dr. Néstor Carlos Kirchner'', Buenos Aires, Argentina

\* Corresponding author. Calle 15 entre 74 y 75 número 2074, Ciudad de La Plata (CP 1900), Buenos Aires, Argentina. Tel.: +54 221 4537904.

E-mail address: maguidi71@yahoo.com.ar (M. Guidi).