

REVISTA DE GASTROENTEROLOGÍA DE MÉXICO <text><section-header><section-header><section-header><section-header><section-header><section-header><section-header><section-header><section-header><section-header><section-header>

CLINICAL IMAGE IN GASTROENTEROLOGY

Transverse ileocolic invagination: An infrequent cause of nonspecific abdominal pain in the adult \ddagger



Invaginación ileo-cólica transversa: causa infrecuente de abdominalgia inespecífica en el adulto

- B. de Andrés-Asenjo*, Z. Gómez-Carmona, F. Blanco-Antona,
- J. Beltrán de Heredia-Rentería

Unidad de Coloproctología, Servicio de Cirugía General y del Aparato Digestivo, Hospital Clínico Universitario, Valladolid, Spain

A 56-year-old woman came to the emergency department presenting with colicky pain in the right iliac fossa of 48h progression that radiated to the right hypochondrium and the epigastrium, associated with diarrhea. She had undergone gastrointestinal evaluation due to complaints of similar episodes over the past 5 months. Abdominal ultrasound image was normal and bowel transit showed a filling defect located in the cecum, suggestive of a tumor (fig. 1). Abdominal examination revealed pain in the right iliac fossa and the epigastrium, with no signs of peritoneal irritation or increased bowel sounds. There were no important alterations in the laboratory tests. Abdominal CAT scans identified a large mass situated in the middle third of the transverse colon with interposition of the proximal ileum inside the ascending-transverse colon suggestive of invagination, with «sausage-shaped» mass or «target sign» images (figs. 2 and 3), and bowel segments of normal caliber. Urgent surgery was indicated, and radical oncologic right hemicolectomy was performed (fig. 4). The anatomopathologic study of the surgical specimen reported poorly differentiated pT1N0 adenocarcinoma of the cecum.

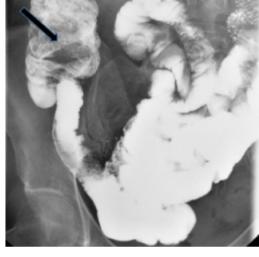

Figure 1 Bowel transit: filling defect in the cecum suggestive of the presence of a tumor (black arrow).

^{*} Please cite this article as: de Andrés-Asenjo B, Gómez-Carmona Z, Blanco-Antona F, Beltrán de Heredia-Rentería J. Invaginación ileo-cólica transversa: causa infrecuente de abdominalgia inespecífica en el adulto. Revista de Gastroenterología de México. 2019;84:100–101.

^{*} Corresponding author. Hospital Clínico Universitario, C/ Ramón y Cajal s/n. 47003 Valladolid, Spain. Tel.: +0034627378590.

E-mail address: beatrizdeandres007@yahoo.es

⁽B. de Andrés-Asenjo).

²²⁵⁵⁻⁵³⁴X/© 2018 Asociación Mexicana de Gastroenterología. Published by Masson Doyma México S.A. This is an open access article under the CC BY-NC-ND license (http://creativecommons.org/licenses/by-nc-nd/4.0/).

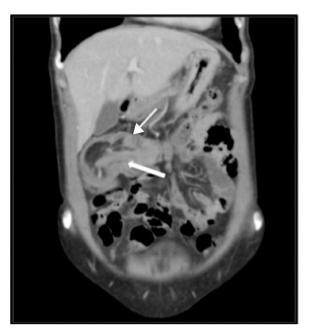

Figure 2 Coronal view of the abdominal CAT scan: invagination of the ileum (thick arrow) in the transverse colon (thin arrow). «Sausage-shaped» mass.

Figure 3 Axial view of the abdominal CAT scan: invagination of the ileum (thin arrow) in the transverse colon (thick arrow). «Target sign» image.

Ethical disclosures

Protection of human and animal subjects. The authors declare that no experiments were performed on humans or animals for this study.

Confidentiality of data. The authors declare that no patient data appear in this article.

Right to privacy and informed consent. The authors declare that no patient data appear in this article.

Financial disclosure

No specific grants were received from public sector agencies, the business sector, or non-profit organizations in relation to this study.

Conflict of interest

The authors declare that there is no conflict of interest.

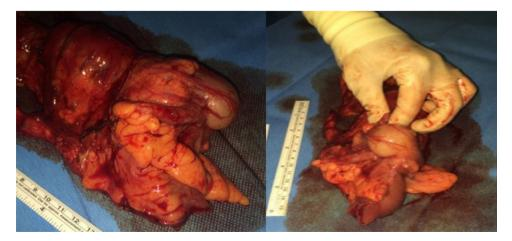

Figure 4 Specimen from the right hemicolectomy, with the cecum occupied by the tumor that retracted the ileum and produced the invagination.