



REVISTA DE GASTROENTEROLOGÍA DE MÉXICO

www.elsevier.es/rgmx



SHORT COMMUNICATION

Endoscopic closure of gastrointestinal perforations and fistulas using the Ovesco Over-The-Scope Clip system at a tertiary care hospital center[☆]



G. Mosquera-Klinger^{a,*}, R. Torres-Rincón^b, J. Jaime-Carvajal^a

^a Unidad de Gastroenterología y Endoscopia Digestiva, Hospital Pablo Tobón Uribe, Medellín, Colombia

^b Departamento de Cirugía General, Hospital Pablo Tobón Uribe, Medellín, Colombia

Received 26 June 2018; accepted 29 October 2018

Available online 7 May 2019

KEYWORDS

Fistula;
Intestinal
perforation;
Esophageal
perforation;
Over-The-Scope Clip
System

Abstract

Introduction and aim: Enteric perforations and fistulas are difficult to manage due to comorbidities, poor nutritional status, and anatomic challenges related to multiple interventions in those patients. The use of endoscopic methods as a nonsurgical approach is increasing. The aim of the present study was to describe the clinical experience with the use of the Ovesco Over-The-Scope Clip system in the closure of perforations, fistulas, and other indications in the digestive tract at a tertiary care hospital center.

Materials and methods: A case series was carried out on patients that underwent lesion closure with the Ovesco clip, within the time frame of January 2015 to December 2017.

Results: The Ovesco clip was used for closure in 14 patients ranging in age from 21-90 years, with different indications: iatrogenic perforations; anastomotic leaks and fistulas; tracheoesophageal fistulas; and esophagogastric perforation. Technical success was achieved in 100% of the patients and clinical success in 78.57%. No complications were reported.

Conclusions: The Ovesco Over-The-Scope Clip system is a safe and effective method for managing gastrointestinal acute perforations and fistulas.

© 2019 Asociación Mexicana de Gastroenterología. Published by Masson Doyma México S.A. This is an open access article under the CC BY-NC-ND license (<http://creativecommons.org/licenses/by-nc-nd/4.0/>).

[☆] Please cite this article as: Mosquera-Klinger G, Torres-Rincón R, Jaime-Carvajal J. Cierre endoscópico de perforaciones y fistulas del tracto digestivo mediante el sistema «Over-the scope clip» (Ovesco), en un centro terciario. Revista de Gastroenterología de México. 2019;84:263–266.

* Corresponding author. Calle 78B, número 69-240, Hospital Pablo Tobón Uribe, Consultorio 149, number 4459149.
E-mail address: gami8203@yahoo.com (G. Mosquera-Klinger).

PALABRAS CLAVE

Fístula;
Perforación
intestinal;
Perforación
esofágica;
Clip Ovesco

Cierre endoscópico de perforaciones y fistulas del tracto digestivo mediante el sistema «Over-the scope clip» (Ovesco), en un centro terciario

Resumen

Introducción y objetivo: Las perforaciones y fistulas enterales son de difícil manejo debido a las comorbilidades, mal estado nutricional y dificultades anatómicas relacionadas con múltiples intervenciones en estos pacientes. La utilización de métodos endoscópicos como abordaje no quirúrgico está incrementado. El objetivo del trabajo es describir la experiencia clínica con el uso del clip Ovesco en el cierre de perforaciones, fistulas y otras indicaciones en el tracto digestivo en un centro terciario.

Material y métodos: Serie de casos en pacientes realizados entre enero de 2015 a diciembre de 2017.

Resultados: Se realizaron 14 casos con diferentes indicaciones: perforaciones iatrógenas; fugas y fistulas anastomóticas; fistulas traqueoesofágicas; cierres de perforaciones esofagogástricas, con rangos de edad (21-90 años). El éxito técnico se logró en el 100%, el éxito clínico fue en el 78.57% de casos. No se reportó ninguna complicación.

Conclusiones: Es un método efectivo y seguro para el manejo de perforaciones agudas y fistulas enterales.

© 2019 Asociación Mexicana de Gastroenterología. Publicado por Masson Doyma México S.A. Este es un artículo Open Access bajo la licencia CC BY-NC-ND (<http://creativecommons.org/licenses/by-nc-nd/4.0/>).

Introduction

The Ovesco Over-The-Scope Clip (OTSC®) system is mounted on an application cap at the distal end of the endoscope in a manner similar to that of a variceal band-ligation cap. The system has been approved for use in humans in Europe since 2009 and in the United States since 2010.^{1,2} Its closure strength is equal to that of manual suture in *ex vivo* porcine models³ and it can grasp all the visceral wall layers, conditioning full-thickness cicatrization without causing adhesions.^{4,5}

The most recognized indications for its use are in iatrogenic acute perforation closure, severe gastrointestinal bleeding, gastrointestinal fistulas, anastomotic defects, fistula correction in bariatric surgery, and closure of natural orifice transluminal endoscopic surgery (NOTES).

The aim of our study was to describe the clinical experience and outcomes using the Ovesco Over-The-Scope Clip system in the closure of gastrointestinal perforations and fistulas at a tertiary care hospital center.

Materials and methods

A case series was carried out on patients above 20 years of age that had Ovesco clip placement within the time frame of January 2015 to December 2017.

Technical success was considered when there was adequate clip placement and release, and clinical success was regarded as the resolution of the gastrointestinal problem and/or endoscopic or radiologic data that demonstrated complete closure of the defect. Case failure was defined as the poor positioning of the Ovesco clip and/or lack of resolution of the gastrointestinal problem.

Complications were considered those related to the endoscopic procedure or damage to the equipment.

Descriptive statistics were used to analyze the results and they were described through range and mean.

The study protocol was approved by the research and ethics committee of the *Hospital Pablo Tobón Uribe* in Medellín, Colombia. All patients signed statements of informed consent prior to the procedure.

Description of the procedure

The types of Ovesco clips and graspers employed, depending on the anatomic site affected, were those for: esophageal closure 11/3a (165 cm), gastric closure 12/6gc (165 cm), and colonic closure 12/6a (220 cm). Endoscopic evaluation of the targeted site was performed, it was then aspirated, the tissue was suctioned and trapped with a Twin Grasper®, and the clip was deployed.

Results

Sixteen Ovesco clips were used in 14 patients with a mean age of 48.3 years (range: 21-90 years). The cases corresponded to 8 women (57.14%) and 6 men.

The Twin Grasper® was used in half of the patients, according to the criterion of the endoscopist, based on the anatomic characteristics and location of the lesion. Clip release was carried out utilizing the suction and trap technique in the rest of the cases. Technical success was achieved in 100% of the cases and clinical success in 78.57%. Case follow-up time was a mean 5 months (range: 1-12 months).

Lesion diameters varied from 5 to 30 mm, with a mean of 17.1 mm.

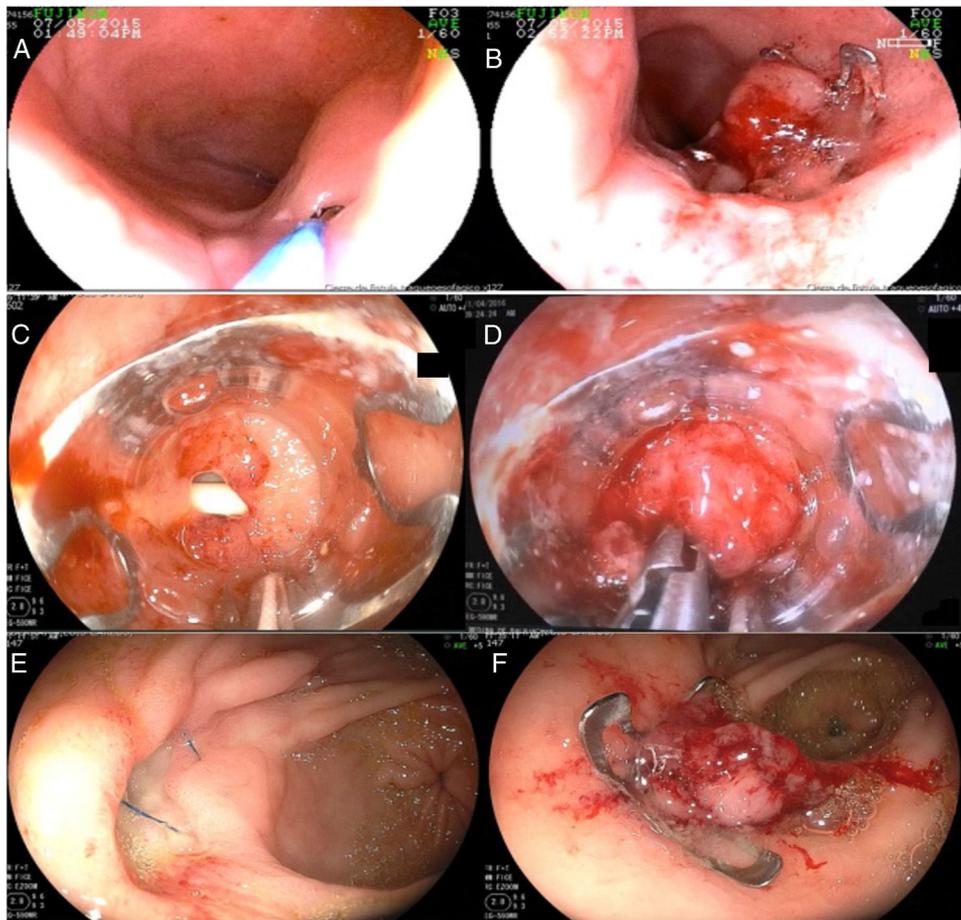

Figure 1 A) A guidewire is passed through a small tracheoesophageal fistula for its adequate identification. B) Ovesco clip released at the fistula site, with complete closure. C) Hiatal hernia perforation during the passage of the nasogastric tube. D) Use of the Twin Grasper®: moment of grasping the tissue to then release the clip. E) Suture dehiscence of the Graham patch in the stomach (anterior wall of the proximal antrum). F) Closure of the fistulous orifice with the Ovesco clip.

In relation to the laboratory tests carried out, albumin was documented in half of the cases and their levels were under the reference value (RV: 3.4-5.2 mg/dl) (range: 1.8-3.2 mg/dl, with a mean of 2.5 mg/dl). Hemoglobin was registered in all the cases (range: 8.1-15.9 mg/dl, with a mean of 10.5 mg/dl). Those findings demonstrated the poor nutritional status in the average patient in our case series.

No complications were registered in relation to Ovesco clip placement.

Results by indication group

Fistula closure

Ovesco clips were used for fistula closure in 10 patients: 2 cases of fistula in the gastroenteric anastomosis; 2 cases of gastroperitoneal fistula associated with bariatric surgery (gastric sunset, gastric sleeve) of 7 mm and 14 mm, respectively; and 2 cases of tracheoesophageal fistula, the first in a patient with HIV/AIDS with a chronic 20 mm fistula due to tuberculosis, and the second due to a 5 mm fistula associated with tracheal polyp resection (figs. 1A and 1B), achieving complete closure in both cases.

The remaining 4 cases were colonic fistulas: the first was a 30 mm colonic perforation due to cosmetic surgery (liposuction); the second was an 8 mm fistula associated with abdominal blunt trauma; the third was a case of multiple colocutaneous fistulas, 18 mm and 20 mm, due to a gunshot wound (thoracoabdominal trauma), requiring 2 Ovesco clips; and the fourth was a case of diverticular perforation that fistulized (measuring 12 mm). Closure was achieved in 75% of the cases.

Acute perforation

Ovesco clips were used in 2 cases of acute perforation: the first was an iatrogenic perforation of a nasogastric tube through a hiatal hernia (5 mm) (figs. 1C and D) and the second was a perforated gastric ulcer, initially managed with a Graham patch that presented with dehiscence one week later (15 mm). Clinical success in that indication was 100% (figs. 1E and F).

Miscellaneous indications: esophageal stent fixation. One case of acute traumatic 6 cm perforation of the esophagus, in which a 10 cm-long covered metallic stent was deployed and successfully fixed with an Ovesco clip to minimize the risk for stent migration.

Upper gastrointestinal bleeding. One case of a patient with gastrotomy that presented with bleeding from an internal granuloma through a fistulous canal. The bleeding episode was severe, with hemodynamic instability. The patient had undergone several endoscopic interventions with adrenaline injection, EndoClip®, and argon plasma that were unsuccessful in controlling the bleeding. An Ovesco clip was placed as a hemostatic and occlusive method.

Discussion

We achieved 100% clinical success in the cases of acute perforation, results similar to those of Parodi et al., who described high effectiveness (90%) in gastrointestinal perforations smaller than 20 mm,⁶ and to the success rate of a multicenter study⁷ that included 20 patients with acute iatrogenic perforations.

Our results in the cases of chronic fistula were encouraging, with clinical success in up to 70%. Success was 100% in the 2 cases of tracheoesophageal fistula. One of the chronic tracheoesophageal fistulas treated measured 20 mm, which was interesting, given that in the case series of Monkemüller et al.,⁸ clinical success was achieved in only half of the cases when the indication was for tracheoesophageal fistula closure. Those authors noted that success with the OTSC® system could decrease in cases with openings larger than 10 mm and those with fibrotic tissue.

In relation to the OTSC® system as a fixation method, good results in anastomotic leaks were described in a case series.⁹

The experience with Ovesco clips in cases of gastrointestinal bleeding refractory to other conventional endoscopic measures has been excellent. In a recent prospective study, clinical success was 100%, with no signs of rebleeding, in 6 patients with upper gastrointestinal bleeding that had dual endoscopic therapy failure.¹⁰

The Ovesco clip can be released after tissue is trapped and suctioned or with the help of a Twin Grasper®. In our study, the Twin Grasper® was used in half of the cases, especially in fibrotic tissues, or when not enough tissue could be brought together for clip release. We agree that the Twin Grasper® is not always required, as demonstrated in the study by Mönkemüller et al.,⁸ in which it was used in 25% of the cases. The grasper has an estimated price of almost 700 USD, and therefore increases the cost of the procedure.

The Ovesco OTSC® system is a promising device with which we obtained high rates of technical and clinical success for different indications. The system has been described in other studies as safe and free from complications.⁶⁻⁸ The

OTSC® system is now clearly a part of the therapeutic arsenal of the advanced endoscopist but may require broader dissemination and use in clinical practice.

Financial disclosure

No financial support was received in relation to this study/article.

Conflict of interest

The authors declare that there is no conflict of interest.

References

1. Banerjee S, Barth BA, Bhat YM, et al., ASGE Technology Committee. Endoscopic closure devices. *Gastrointest Endosc.* 2012;76:244–51.
2. Angsuwatcharakon P, Prueksapanich P, Kongkam P, et al. Efficacy of the Ovesco clip for closure of endoscope related perforations. *Diagn Ther Endosc.* 2016;2016:9371878.
3. Voermans RP, Vergouwe F, Breedveld P, et al. Comparison of endoscopic closure modalities for standardized colonic perforations in a porcine colon model. *Endoscopy.* 2011;43:217–22. *Endoscopic closure devices.*
4. von Renteln D, Vassiliou MC, Rothstein RI. Randomized controlled trial comparing endoscopic clips and over-the-scope clips for closure of natural orifice transluminal endoscopic surgery gastrotomies. *Endoscopy.* 2009;41:1056–61.
5. Junquera F, Martínez Bauer E, Miquel M, et al. Ovesco: un sistema promotor de cierre endoscópico de las perforaciones del tracto digestivo. *Gastroenterol Hepatol.* 2011;34:538–72.
6. Parodi A, Repici A, Pedroni A, et al. Endoscopic management of GI perforations with a new over-the-scope clip device (with videos). *Gastrointest Endosc.* 2010;72:881–6.
7. Mangiavillano B, Caruso A, Manta R, et al. Over-the-scope clips in the treatment of gastrointestinal tract iatrogenic perforation: A multicenter retrospective study and a classification of gastrointestinal tract perforations. *World J Gastrointest Surg.* 2016;8:315–20.
8. Mönkemüller K, Peter S, Toshniwal J, et al. Multipurpose use of the “bear claw” (over-the-scope-clip system) to treat endoluminal gastrointestinal disorders. *Dig Endosc.* 2014;26:350–7.
9. Toshniwal J, Zabielski M, Fry LC, et al. Combination of the “bear claw” (over-the-scope-clip system) and fully covered stent for the treatment of post-operative anastomotic leak. *Endoscopy.* 2012;44 Suppl 2 UCTN:E288–9.
10. Goenka MK, Rai VK, Goenka U, et al. Endoscopic management of gastrointestinal leaks and bleeding with the over-the-scope clip: A prospective study. *Clin Endosc.* 2017;50:58–63.