

# REVISTA DE GASTROENTEROLOGÍA DE MÉXICO

www.elsevier.es/rgmx



### CLINICAL IMAGE IN GASTROENTEROLOGY

# Dumbbell-shaped leiomyoma of the transverse colon\*



Leiomioma «dumbbell» de colon transverso

A. Ruiz de la Hermosa a,\*, D. Roldán-Cortés b, G. Paseiro-Crespo a

Colonic leiomyomas of the colon are infrequent entities, the most common of which are sessile and intraluminal lesions that can be endoscopically resected. They arise from the muscularis propria or the muscularis mucosae, but can invade the serosa, intestinal lumen, or both. A 60-year-old man had the incidental finding, on a computerized

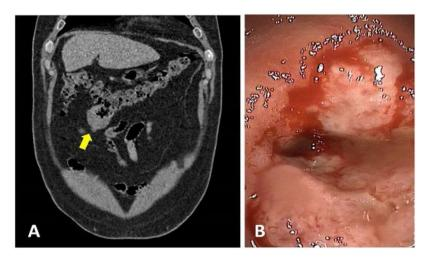

Figure 1 A) CT coronal view, showing the dumbbell-shaped lesion (arrow) of the transverse colon. B) Colonoscopic image, showing a friable and strictured lesion.

E-mail address: aliciaruiz9@hotmail.com

(A. Ruiz de la Hermosa).

<sup>&</sup>lt;sup>a</sup> Cirugía General y del Aparato Digestivo, Hospital Universitario Infanta Leonor, Madrid, Spain

<sup>&</sup>lt;sup>b</sup> Anatomía Patológica, Hospital Universitario Infanta Leonor, Madrid, Spain

<sup>☆</sup> Please cite this article as: Ruiz de la Hermosa A, Roldán-Cortés D, Paseiro-Crespo G. Leiomioma «dumbbell» de colon transverso. Rev Gastroenterol Méx. 2022;87:106-107.

<sup>\*</sup> Corresponding author. Hospital Universitario Infanta Leonor, Servicio de Cirugía General y Del Aparato Digestivo, Calle Gran Vía del Este 80, 28031 Madrid, Spain. Tel.: +34 91 191 80 00.

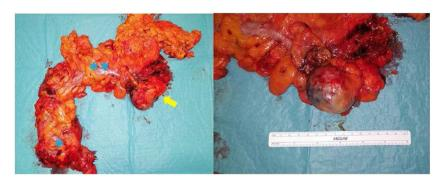

Figure 2 Specimen from the extended right hemicolectomy, in which the cecum (\*), transverse colon (\*\*), and dumbbell-shaped leiomyoma (arrow) can be seen.

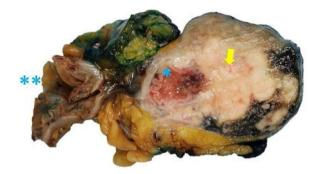

**Figure 3** Dumbbell lesion with extraluminal (arrow) and intraluminal growth, partially stricturing the intestinal lumen (\*), resulting in its characteristic shape. The specimen also shows the normal section of the intestinal lumen (\*\*).

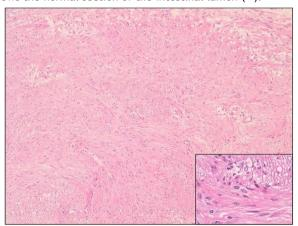

**Figure 4** Fusiform cells with an orthogonal fascicular distribution, with the presence of numerous mastocytes and the absence of mitosis, atypia, and necrosis.

tomography (CT) scan, of a 5 cm lesion, with a diverticular morphology, in the transverse colon (Fig. 1A). Colonoscopy identified a strictured and ulcerated lesion that impeded the passage of the colonoscope, but histologically, was benign (Fig. 1B). Surgical treatment revealed a dumbbell-shaped lesion, dependent on the antimesenteric border of the colon. Laparoscopic extended right hemicolectomy was performed (Fig. 2). Pathologic anatomy described a dumbbell lesion with intraluminal and extraluminal growth (Fig. 3)

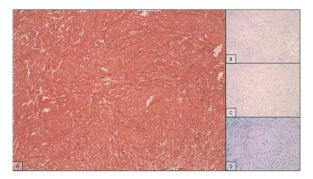

**Figure 5** Immunohistochemical technique, in which the cells express smooth muscle actin (A) and are negative for C-kit (B) and S100 (C), with a low Ki67 proliferation index (D).

and cellular proliferation arranged in fascicles (Fig. 4). Immunohistochemistry revealed cells with intense and diffuse smooth muscle actin expression (Fig. 5). The majority of these tumors are asymptomatic, such as in our patient, but they can produce pain, bleeding, or obstruction. They are benign tumors, but can recur and metastasize, making their follow-up necessary.

#### Ethical disclosures

The authors declare that no experiments were conducted on humans or animals for the present article, that they have followed the protocols of their work center on the publication of patient data, and that they have preserved patient confidentiality and anonymity at all times. Informed consent was requested from the patient for the surgical intervention and it included a section stating the possibility of utilizing images or clinical data for scientific purposes.

## Financial disclosure

No financial support was received in relation to this article.

#### Conflict of interest

The authors declare that there is no conflict of interest.